Magnetic Resonance Imaging Role in Metastatic Liver Disease

O Papel da Ressonância Magnética em Doença Hepática Metastática

Tomás França de Santana¹, José Laert¹, Nuno Lupi Manso¹, Gustavo Felipe Luersen^{1,2}, António Pedro Matos¹

> Autor Correspondente/Corresponding Author: Tomás Franco de Santana [tomas.santana@cuf.pt] ORCID iD: https://orcid.org/0000-0001-5280-0251

RESUMO

Este trabalho procura descrever o papel da ressonância magnética (RM) na deteção, caracterização e monitorização de metástases hepáticas em comparação com outros exames de imagem, através de uma revisão bibliográfica e exemplos ilustrativos da prática clínica dos autores.

As vantagens da RM neste contexto serão descritas, com ênfase na utilidade de contraste hepato-específico.

A avaliação comparativa dos exames de imagem demonstra que a RM é o método mais sensível e específico, sendo estas vantagens ainda mais expressivas com a utilização de contraste hepato-específico, demonstrando benefícios de custo-eficácia no tratamento destes doentes.

Os autores são da opinião que, assumindo que a técnica está disponível, o estadiamento de doentes que implique a avaliação de metástases hepáticas deve incluir uma ressonância abdominal, se possível com contraste hepato--específico.

PALAVRAS-CHAVE: Fígado/diagnóstico por imagem; Neoplasias do Fígado/diagnóstico por imagem; Ressonância Magnética

ABSTRACT

The objective of this study is to provide a comprehensive overview of the utilization of magnetic resonance imaging (MRI) in the identification, characterization, and monitoring of liver metastatic disease, in contrast to alternative imaging modalities, through a bibliographical review and illustrative examples from the author's clinical practice. The advantages of MRI in this specific context will be explored, emphasizing the utility of hepatospecif-

Recebido/Received: 2023-04-27 - Aceite/Accepted: 2024-04-07 - Publicado online/Published online: 2024-05-07 Conflicts of interest: The authors have no conflicts of interest to declare.

^{1.} Serviço de Radiologia Hospital CUF Tejo, Lisboa, Portugal. 2. Serviços de Radiologia, Hospital Curry Cabral, Lisboa, Portugal © Author(s) (or their employer(s)) and Gazeta Médica 2024. Re-use permitted under CC BY-NC 4.0. No commercial re-use.

[©] Autor(s) (or their employer(s)) and Gazeta Medica 2024. Re-use permitted under CC BY-NC 4.0. No commercial re-use. © Autor (es) (ou seu (s) empregador (es)) e Gazeta Médica 2024. Reutilização permitida de acordo com CC BY-NC 4.0. Nehuma reutilização comercial.

ic contrast agents and the limitations associated with alternative imaging modalities. A comparative analysis of these methods shows that MRI is the most sensitive and specific modality, even more so when using hepatospecific contrast agents, proving to have cost-effectiveness benefits in patient management. It is the authors' opinion that, provided the technique is available, oncological patient staging where hepatic metastatic disease is a concern should include an abdominal MRI, if possible, with hepatospecific contrast.

KEYWORDS: Liver/diagnostic imaging; Liver Neoplasms/ diagnostic imaging; Magnetic Resonance Imaging

INTRODUCTION

To describe magnetic resonance imaging's (MRI) role in the detection, characterization, and follow-up of liver metastatic disease in comparison to ultrasonography (US), computed tomography (CT), and positron emission tomography computed tomography (PET-CT).

METHODS

A bibliographical review on the subject was performed, and abdominal studies from the author's institutional PACS were selected as illustrative examples.

RESULTS

The liver is the second-commonest site of metastatic disease dissemination, the first being the lymphatic system. Moreover, secondary lesions are found with greater frequency compared to primary liver tumors.¹

The most common primary tumors that are associated with liver metastases are colorectal carcinoma (40%), stomach tumors (20%), pancreatic tumors (20%), breast tumors (10%), and lung tumors (10%).²

Imaging is essential in the detection and characterization of metastatic disease, determining the patient's oncological stage. According to the most recent treatment options and contingent on multiple factors, patients with oligometastatic disease may undergo surgical metastatic resection or ablation with curative intent, making a precise determination of the number, location, and dimension of hepatic metastases crucial for treatment planning.³ Therefore, nowadays, the diagnosis of a metastatic liver is not enough, and a per-lesion detection is of paramount relevance.

Stage IV colorectal cancer (CRC) is characterized by the presence of distant metastases, which can be either confined to a single organ/location (stage IVa) or involve multiple organs/locations or the peritoneum (stage IVb). There has been a notable shift in the management of stage IV or metastatic CRC over the past decade, resulting in a substantial improvement in the overall survival of affected individuals. Specifically, the average survival duration has increased from less than 6 months to nearly 2 years.⁴ The success achieved in treating oligometastatic liver disease can be attributed, in part, to the enhanced utilization of hepatic surgery and/or local ablation, in addition to the implementation of new chemotherapy regimens. However, it is important to note that these interventions are only feasible following a comprehensive imaging evaluation.

Imaging is also determinant when it comes to evaluating chemotherapy and radiotherapy responses, as well as in the detection of recurrence after liver surgery or local ablation treatment.⁵

The presentation of hepatic metastatic disease encompasses a wide range of manifestations. Liver metastases often manifest as multiple focal lesions, although they can also occur as solitary masses or, less commonly, as confluent masses.²

Solid liver metastases can be classified as either hypovascular or hypervascular.¹ Hypovascular metastases typically encompass CRC, gastric, and lung malignancies. Hypervascular liver metastases can be found in renal cell carcinoma (particularly in clear-cell type tumors), neuroendocrine tumors, melanoma, thyroid carcinoma, and gastrointestinal stromal tumors. Breast cancer liver metastases may result in both hypovascular and hypervascular secondary hepatic lesions. Cystic liver metastases often arise from cystic primary tumors, such as ovarian carcinoma and mucinous cystadenocarcinoma of gastrointestinal or pancreatic origin. These cystic secondary lesions may also arise from solid primaries such as gastrointestinal stromal tumor, leiomyosarcoma, malignant melanoma, carcinoid, and pheochromocytoma. Hepatic metastases with calcifications may result from ovarian or gastrointestinal mucinous adenocarcinomas and breast, lung, renal, and medullary thyroid carcinomas.^{4,6,7}

This article aims to describe MRI's role in the detection, characterization, and monitoring of liver metastatic disease in comparison to US, CT, and PET-CT.

MAGNETIC RESONANCE IMAGING

MRI provides an excellent morphological and functional evaluation of the liver, making it extremely useful in the detection of hepatic metastases.

Diffusion-weighted imaging (DWI), a functional MRI sequence that informs on molecular activity and cellular function, can be useful in focal liver lesion detection and characterization, as well as in treatment response monitoring.⁸

Intravenous gadolinium-based contrast should be used in the setting of possible metastatic liver disease. Extracellular contrast agents are the most commonly used for most MRI studies, abdominal or not. These agents have shown a sensitivity of 90% and a specificity of 87% in the evaluation of hepatic metastases.⁹

Hepatospecific contrasts (Gadoxetate disodium/Primovist® and Gadobenate dimeglumine/Multihance®) have shown even better results in metastatic liver lesion characterization. These gadolinium-based contrast agents enter normal hepatocytes, being able to determine whether focal hepatic lesions are hepatocellular or not, while also providing the same information extracellular contrasts allow. In a subsequent phase, they are partially excreted through the biliary tree, allowing for enhancement of hepatocytes, hepatocellular lesions, and biliary ducts when non-hepatocellular lesions show reduced enhancement.¹⁰

Gadoxetate disodium is rapidly excreted, leading to a fast excretory phase, allowing for a shorter exam duration. On the contrary, gadobenate dimeglumine has a long excretory phase requiring an acquisition at a later time, often needing two acquisition timings in the same day that may cause exam scheduling difficulties. Despite that, gadobenate dimeglumine has a cost comparable to extracellular gadolinium contrast agents, while gadoxetate disodium has a significantly higher cost.¹¹

Gadolinium-based contrast agents are related to fewer allergic adverse event occurrences in comparison to iodinated contrasts. Systemic nephrogenic fibrosis is an uncommon complication that is usually related to an underlying deficit in renal function. These occur mostly when utilizing class I gadolinium contrast agents. Class III agents are more recent and should be taken with some precautions, as there is not enough data regarding their possible adverse reactions as of yet. Gadoxetate disodium is a group III contrast agent and should be administered with a relative concern regarding the patient's renal function. Class II agents such as gadobenate dimeglumine and most non-hepatospecific extracellular contrasts applied in clinical practice are safer. Despite that, a glomerular filtration rate under 30 or a patient undergoing dialysis should warrant a cost-benefit analysis regarding the exam's expected value.¹²

Abdominal MRI with hepatospecific contrast alongside DWI has shown a sensitivity of 98%, a specificity of 95%, and a negative predictive value of 100% in the detection of hepatic metastatic disease, being especially relevant in small hepatic lesions that may be missed in other modalities.¹³

PET-MRI is a relatively recent and noninvasive hybrid imaging method that superimposes PET's radioisotope uptake with MRI's excellent tissue characterization. It is still a markedly underutilized technique. Beiderwellen *et al* have found that it has sensitivity and specificity of 97% and 100% in the detection of hepatic metastases^{14,15} (Fig. 1).

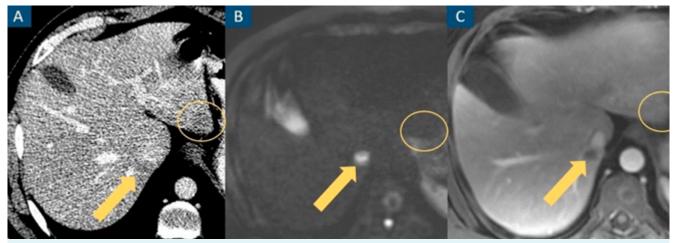

FIGURE 1. CT misses a true hepatic lesion and detects a pseudolesion. Axial contrast-enhanced venous phase CT image **(A)**, axial diffusion-weighted image at b=1000 **(B)** and axial contrast-enhanced portal venous phase fat-suppressed T1-weighted image **(C)**. A hepatic nodule **(arrow)** is inconspicuous on CT and evident on MRI. An apparent hepatic nodule on CT **(circle)** has no expression on MRI.

ULTRASONOGRAPHY

US is a widely available, low-cost, and safe imaging modality that may be used to evaluate liver metastases. Despite these advantages, its dependence on operator and body habitus, poor detection of some lesions (namely isoechoic, small (<3-5 mm), and deep-seated lesions), inability to differentiate metastases from other primary liver tumors, and difficulty in precisely mapping lesions for future reference and comparison significantly limit its use for oncologic staging and follow-up. Subdiaphragmatic lesions, chronic hepatic disease, and severe hepatic steatosis, often induced by chemotherapy, may also limit the characterization of metastatic disease. For these reasons, US has low sensitivity and specificity when it comes to detecting liver metastases (60%-65% and 50%-60%, respectively). Hepatic lesion characterization can be improved using contrast-enhanced ultrasound.^{2,16}

COMPUTED TOMOGRAPHY

CT is the mainstay modality for liver metastatic disease evaluation, in part due to its fast acquisition, low cost, and widespread availability. Through contrast-enhanced multiphasic acquisitions, high-resolution images are obtained, which allow for the detection and mapping of hepatic lesions, liver volumetry, and evaluation of the rest of the body. Its disadvantages include the use of ionizing radiation, especially relevant in oncological patients that often require several follow-up studies, and the use of iodinated contrast, which can be limited in patients with renal insufficiency and has more adverse reactions in comparison to gadolinium-based contrasts. Some hepatic lesions cannot be accurately characterized, such as adenomas or focal nodular hyperplasias, requiring a further MRI evaluation. CT has a sensitivity of 79%-98% and a specificity of 77% in the detection of liver metastases from colorectal carcinoma.17

CT has shown limitations in the detection of liver metastases under 1 cm, especially after neoadjuvant chemotherapy and associated diffuse fatty infiltration of the liver¹⁸ (Fig. 2).

POSITRON EMISSION TOMOGRAPHY COMPUTED TOMOGRAPHY

PET-CT, namely using fluorine-18-labeled fluorodeoxyglucose (FDG), is less sensitive in detecting liver metastases (66%–93%) than CT and MRI, in part due to the poor detection of lesions under 1 cm and the poor detection of lesions after chemotherapy. This modality is useful in evaluating extra-hepatic disease. Other disadvantages include its elevated cost, low availability, and elevated ionizing radiation dose (higher than CT)¹⁹ (Fig. 3 and Table 1).

Some studies have found that the more sensitive detection and better characterization of hepatic metastatic disease in colorectal cancer that MRI provides in comparison to triphasic CT allow for more accurate and cost-effective patient management. Saing et al developed a model with a defined population of patients with colorectal cancer and suspected liver metastases that demonstrated an increase in sensitivity and equal specificity in the evaluation of liver metastatic disease when comparing CE-MRI with CE-CT. These benefits translated into a significant cost-effectiveness gain in patient management, which was found despite the increased cost entailed by performing the exam. An even greater cost-effectiveness gain was described when utilizing gadobenate dimeglumine hepatospecific contrast.²⁰

The VALUE Trial, conducted by Zech *et al*, and the study by Castell *et al* both reported comparable results. Zech *et al* compared extracellular contrast to gadobenate dimeglumine, while Castell *et al* compared it to gadoxetate disodium. These investigations specifically focused on patients diagnosed with colorectal cancer.^{21,22}

More recently, similar results regarding the cost-benefit gains of contrast-enhanced MRI in comparison to contrast-enhanced CT were found in the hepatic metastatic evaluation of pancreatic cancer.²³

It is the authors' opinion that, provided the technique is available, oncological patient staging where hepatic metastatic disease is a concern should include an abdominal MRI, at least with extracellular contrast agents. As above stated, an even more significant advantage in lesion characterization is achieved with hepatospecific contrast-enhanced MRI, however, its limitations may limit its use in some situations (Table 2).

CONCLUSION

In comparison to other imaging modalities, MRI is significantly more sensitive in the detection of hepatic metastatic disease, allowing for a more accurate and timely diagnosis even in the setting of small lesions (under 1 cm), hepatic steatosis, or post-chemotherapy patients, allowing for more cost-effective patient management. These advantages are even more evident when utilizing hepatospecific contrasts. Provided the

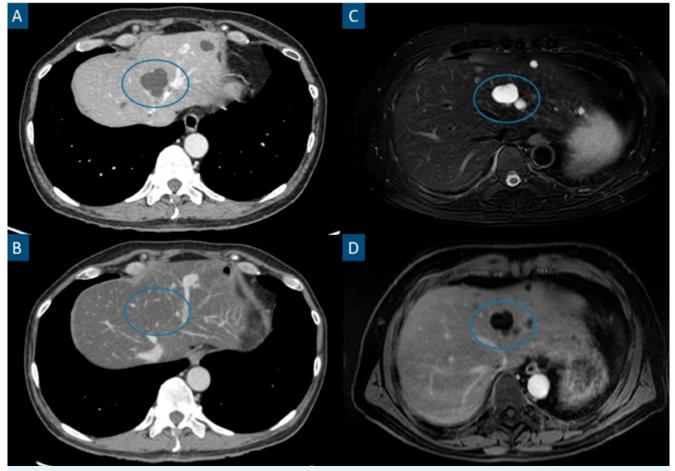

FIGURE 2. Steatotic liver hiding previously easily identifiable hypodense hepatic lesions in CT. Axial contrast-enhanced portal phase CT images (A and B), axial fat-suppressed T2-weighted image (C) and axial contrast-enhanced portal phase T1-weighted image (D).

Patient with a stage IV clear cell renal cell carcinoma.

A shows a hepatic cyst (circle), characterized by a hypodense, non-enhancing and well-marginated hepatic lesion.

The patient underwent a chemotherapy cycle after the previously mentioned study and **B** was a follow-up CT performed 6 months later. **B** shows a noticeably steatotic liver, characterized by a low parenchymatous density. In this setting, hypovascular lesions such as cysts or most metastatic lesions may become inconspicuous as is the case in **B**.

MRI (C and D) easily identify these lesions (circles) in the steatotic liver as T2 hyperintense non-enhancing lesions.

TABLE 1. Summary of the characteristics of each imaging modality.

	ADVANTAGES	DISADVANTAGES
US	 Very low cost Widespread availability No ionizing radiation 	 Operator dependent Body habitus dependent Poor lesion detection, mapping, characterization and follow-up
СТ	 Low cost Good availability Good lesion detection, mapping, characterization and follow-up Full-body evaluation for other metastatic sites 	 Unable to accurately distinguish some benign and malignant hepatic focal lesions Lower sensitivity in the detection of hepatic metastases in steatotic livers Iodinated contrast has more adverse reactions in comparison to gadolinium based contrasts, especially in patients with chronic renal disease Moderate ionizing radiation dose
PET-CT	• Full-body evaluation for other metastatic sites	 Low sensitivity in hepatic metastases under 1 cm or after chemotherapy High ionizing radiation dose High cost Very low availability

REVIEW ARTICLE

	ADVANTAGES	DISADVANTAGES
MRI with extracellular contrast	 More sensitive in metastatic lesion detection, mapping Better hepatic lesion characterization and follow- up than CT Accurate in the setting of hepatic steatosis Good sensitivity in hepatic metastases under 1 cm More cost-effective that CT Less adverse reactions that iodinated contrast 	 Some hepatocellular hepatic lesions can't be accurately distinguished Depends on patient cooperation Patients with some metallic prosthetics or other devices
MRI with hepato- -specific contrast	 Most sensitive in metastatic lesion detection. Best at liver lesion characterization and follow-up Accurate in the setting of hepatic steatosis Good sensitivity in hepatic metastases under 1 cm Can reliably diagnose most focal hepatic lesions Most cost-effective method Less adverse reactions that iodinated contrast Gadobenate dimeglumine has a similar cost to extracellular contrast 	 Low availability Depends on patient cooperation Patients with some metallic prosthetics or other devices Gadoxetate disodium has a higher cost Gadobenate dimeglumine excretory phase is acquired approximately 1 hour after injection, potentially leading to scheduling difficulties

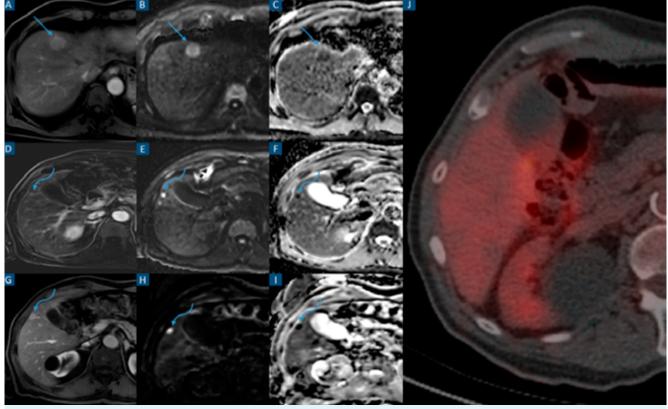

FIGURE 3. Liver metastasis undetected in intra-operatory hepatic ultrasound and PET-CT.

Axial contrast-enhanced T1-weighted images on the arterial phase (A, D and G), and diffusion-weighted images at high b values (B, E and H) and ADC maps (C, F and I). Axial PET-CT with FDG (J).

Patient with adenocarcinoma of the descending colon. Staging contrast-enhanced abdominal MRI was performed (A to F).

A, B and C show a 20 mm highly restrictive hypervascular hepatic metastatic lesion in segment IVa (straight arrows).

D, E and F show a 7 mm highly restrictive hepatic metastatic lesion in segment V (curved arrows).

Intra-operatory hepatic ultrasound was performed only detecting the 20 mm lesion. Surgery consisting of a left hemicolectomy and single metastasectomy was performed. Histology revealed a metastatic adenocarcinoma lesion.

Follow-up abdominal contrast-enhanced MRI performed 14 months later (G to I).

G, H and I show an increase in size of the non-resected and previously described metastatic lesion in segment V (curved arrows).

<code>PET-FDG (I)</code> acquired 3 days after the most recent MRI (G to I).

No radioisotope uptake is detected in the previously mentioned lesion's topography.

TABLE 2. Sensitivity and specificity of each imaging modality.

	Sensitivity	Specificity	References
US	60%-65%	50%-60%	17
СТ	79%-98%	77%	18
PET-CT (lesion-based analysis)	60%	79%	20
MRI with extracellular contrast	90%	87%	9
MRI with hepatospecific contrast	98%	95%	13
PET-MRI	97%	100%	15,16

technique is available, it is the author's opinion that oncological patient management (staging or follow-up) where hepatic metastatic disease is a concern should include an abdominal MRI, if possible, utilizing hepatospecific contrast.

DECLARAÇÃO DE CONTRIBUIÇÃO /CONTRIBUTORSHIP STATEMENT

TFS: Pesquisa bibliográfica, seleção de casos e escrita do artigo

JL E NLM: Revisão

GFL E APM: Revisão e supervisão

Todos os autores aprovaram a versão final do artigo.

TFS: Bibliographical research, case selection and article writing

JL AND NLM: Revision

GFL AND APM: Revision and supervision

All authors approved the article's final version.

RESPONSABILIDADES ÉTICAS

CONFLITOS DE INTERESSE: Os autores declaram não possuir conflitos de interesse.

SUPORTE FINANCEIRO: O presente trabalho não foi suportado por nenhum subsidio o bolsa ou bolsa.

PROVENIÊNCIA E REVISÃO POR PARES: Não comissionado; revisão externa por pares.

ETHICAL DISCLOSURES

CONFLICTS OF INTEREST: The authors have no conflicts of interest to declare.

FINANCIAL SUPPORT: This work has not received any contribution grant or scholarship.

PROVENANCE AND PEER REVIEW: Not commissioned; externally peer reviewed.

REFERENCES

- 1. Tsilimigras DI, Brodt P, Clavien PA, Muschel RJ, D'Angelica MI, Endo I, et al. Liver metastases. Nat Rev Dis Primers. 2021;7:27. doi: 10.1038/s41572-021-00261-6.
- Freitas PS, Janicas C, Veiga J, Matos AP, Herédia V, Ramalho M. Imaging evaluation of the liver in oncology patients: A comparison of techniques. World J Hepatol. 2021;13:1936-55. doi: 10.4254/wjh.v13.i12.1936.
- 3. Hamad A, Underhill J, Ansari A, Thayaparan V, Cloyd JM, Li Y, et al. Surgical treatment of hepatic oligometastatic pancreatic ductal adenocarcinoma: An analysis of the National Cancer Database. Surgery. 2022;171:1464-70. doi: 10.1016/j. surg.2021.12.029.
- 4. Wang J, Li S, Liu Y, Zhang C, Li H, Lai B. Metastatic patterns and survival outcomes in patients with stage IV colon cancer: A population-based analysis. Cancer Med. 2020;9:361-73. doi: 10.1002/cam4.2673.
- Tirumani SH, Kim KW, Nishino M, Howard SA, Krajewski KM, Jagannathan JP, et al. Update on the role of imaging in management of metastatic colorectal cancer. Radiographics. 2014;34:1908-28. doi: 10.1148/rg.347130090.
- Matos AP, Altun E, Ramalho M, Velloni F, Alobaidy M, Semelka RC. An overview of imaging techniques for liver metastases management. Expert Rev Gastroenterol Hepatol. 2015;9:1561–76.
- Ichikawa S, Morisaka H, Omiya Y, Onishi H. Distinction between hepatocellular carcinoma and hypervascular liver metastases in non-cirrhotic patients using gadoxetate disodiumenhanced magnetic resonance imaging. Can Assoc Radiol J. 2022;73:639-46. doi: 10.1177/08465371221085516.
- Baliyan V, Das CJ, Sharma R, Gupta AK. Diffusion weighted imaging: Technique and applications. World J Radiol. 2016;8:785-98. doi: 10.4329/wjr.v8.i9.785.
- Schulz A, Viktil E, Godt JC, Johansen CK, Dormagen JB, Holtedahl JE, et al. Diagnostic performance of CT, MRI and PET/ CT in patients with suspected colorectal liver metastases: the superiority of MRI. Acta Radiol. 2016;57:1040–8.
- Maino C, Vernuccio F, Cannella R, Cortese F, Franco PN, Gaetani C, et al. Liver metastases: The role of magnetic resonance imaging. World J Gastroenterol. 2023;29:5180-97. doi: 10.3748/wjg.v29.i36.5180.
- 11.Frydrychowicz A. Review of hepatobiliary contrast agents: Current applications and challenges. Clinical Liver Disease. 2018;11:22-6. doi: 10.1002/cld.688.
- 12. ACR Committee on Drugs and Contrast Media, Americam College of Radiology. ACR Manual Contrast Media, v10.3 2022. [accessed Jan 2023]. Available at: https://www.acr.org/-/media/ACR/Files/Clinical-Resources/Contrast_Media.pdf

- 13. Cho JY, Lee YJ, Han HS, Yoon YS, Kim J, Choi Y, et al. Role of gadoxetic acid-enhanced magnetic resonance imaging in the preoperative evaluation of small hepatic lesions in patients with colorectal cancer. World J Surg. 2015;39:1161-6. doi: 10.1007/s00268-015-2944-5.
- 14. Jeong WK, Kim YK, Song KD, Choi D, Lim HK. The MR imaging diagnosis of liver diseases using gadoxetic acid: emphasis on hepatobiliary phase. Clin Mol Hepatol. 2013;19:360-6. doi: 10.3350/cmh.2013.19.4.360.
- 15. Vitor T, Martins KM, Ionescu TM, Cunha ML, Baroni RH, Garcia MR, et al. PET/MRI: a novel hybrid imaging technique. Major clinical indications and preliminary experience in Brazil. Einstein. 2017;15:115-8. doi: 10.1590/S1679-45082017MD3793.
- 16. Akkus Gunduz P, Ozkan E, Kuru Oz D, Soydal C, Araz M, Erden GA, et al. Clinical value of fluorine-18-fluorodeoxyglucose PET/MRI for liver metastasis in colorectal cancer: a prospective study. Nucl Med Commun. 2023;44:150-60. doi: 10.1097/MNM.00000000001651.
- 17. Cantisani V, Grazhdani H, Fioravanti C, et al. Liver metastases: Contrast-enhanced ultrasound compared with computed tomography and magnetic resonance. World J Gastroenterol. 2014;20:9998-10007. doi:10.3748.
- 18. Sahani DV, Bajwa MA, Andrabi Y, Bajpai S, Cusack JC. Current status of imaging and emerging techniques to evaluate liver metastases from colorectal carcinoma. Ann Surg. 2014; 259: 861-72. doi: 10.1097/SLA.00000000000525

- Dioguardi Burgio M, Bruno O, Agnello F, Torrisi C, Vernuccio F, Cabibbo G, et al. The cheating liver: imaging of focal steatosis and fatty sparing. Expert Rev Gastroenterol Hepatol. 2016;10:671–8.
- Maffione AM, Lopci E, Bluemel C, Giammarile F, Herrmann K, Rubello D. Diagnostic accuracy and impact on management of (18)F-FDG PET and PET/CT in colorectal liver metastasis: a meta-analysis and systematic review. Eur J Nucl Med Mol Imaging. 2015;42:152-63. doi: 10.1007/s00259-014-2930-4.
- 21. Saing S, Haywood P, Duncan JK, Ma N, Cameron AL, Goodall S. Cost-effective imaging for resectability of liver lesions in colorectal cancer: an economic decision model. ANZ J Surg. 2018;88:E507-11. doi: 10.1111/ans.14194.
- 22. Zech CJ, Justo N, Lang A, Ba-Ssalamah A, Kim MJ, Rinde H, et al. Cost evaluation of gadoxetic acid-enhanced magnetic resonance imaging in the diagnosis of colorectal-cancer metastasis in the liver: Results from the VALUE Trial. Eur Radiol. 2016;26:4121-30. doi: 10.1007/s00330-016-4271-0.
- 23. Castell J, Bernal C, De Marcos JÁ, Cugat E, Ramón E, Tellado JM. PMD31 Economic Evaluation of Primovist versus Extracellular Contrast in Imaging of Liver Metastases of Colorectal Origin. Value Health.2011;14:A249 50.
- 24. Gassert FG, Ziegelmayer S, Luitjens J, Gassert FT, Tollens F, Rink J, et al. Additional MRI for initial M-staging in pancreatic cancer: a cost-effectiveness analysis. Eur Radiol. 2022;32:2448-56. doi: 10.1007/s00330-021-08356-0.